

editorial

03 Dear Reader I Dr Yoshio Yahata, Guest Editor

special

06 Laser in endodontics (Part I) | Prof Giovanni Olivi et al.

research

10 Root-canal anatomy of the permanent mandibular first molar—Clinical implications and recommendations | Dr Carlos Heilborn *et al.*

case report

- 14 **Revascularisation of the necrotic open apex** I Dr Antonis Chaniotis
- 18 When nature laughs at endodontists: Two case reports | Dr Bojidar Kafelov
- 20 Diagnosis of vertical root fractures using CBCT and an alternative treatment modality | Dr Senem Yiğit Özer
- 24 Bypassing a fractured instrument | Dr Rafaël Michiels

clinical technique

roots

28 **The WaveOne single-file reciprocating system** | Dr Julian Webber *et al.* 34 **R-phase advantages in shaping curves** I Dr Philippe Sleiman

feature

38 An interview with Dr Martin Rickert, Executive Chairman Sanavis Group

industry report

40 Filling root-canal systems— The Calamus 3D Obturation Technique

industry news

46 **The EndoWave hybrid concept:** Effective and reliable root-canal preparation

meetings

48 International Events

about the publisher

- 49 I submission guidelines
- 50 l imprint

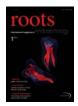

Cover image courtesy of Prof Marco Versiani and Prof Manoel D. Sousa Neto, Ribeirão Preto Dental School, University of São Paulo.

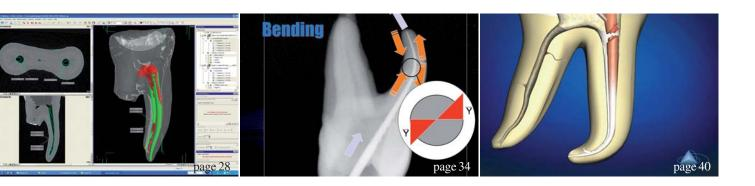





Simplicity is the real innovation



- Only one NiTi instrument per root canal in most cases
- Decreases the global shaping time by up to 40%
- Reciprocating technology respecting the root canal anatomy
- Single use as new standard of care

