

# 3-D alveolar ridge reconstruction in a case with severe bone loss

Author\_Prof Dr Marcel Arthur Wainwright, Germany

## \_Introduction

A high clinical evidence of grafting procedures from extraoral autologous donor sites like i.e. from the iliac crest in difficult bone loss sites is still the practice in oral or oral-maxillofacial surgery. However, the invasive surgery combined with a prevalence of patients morbidity and suffer is an issue to discuss the persisting legitimation of this procedure. Since the appearance of reliable bone substitute materials with or without any autologous bone added, the positive results concerning longterm stability of regenerated bone even in difficult cases have become very predictable.

This article will point out in a case report the reliability of alternative and less invasive techniques for 3-D bone reconstruction in the mandible and question

the necessity of iliac hip grafts for intraoral bone augmentation.

## \_Materials and methods

A female patient aged 48 years old with a severe and advanced periodontitis in the maxilla and the mandible came into our clinic with the desire of a complex treatment plan with an implant retained denture in both jaws. This case report will pinpoint the treatment of the mandible. A CBVT was revealing massive bone loss in height and width in the mandible arch from canine to canine and apical cyst at tooth 23, 26 and 28 (Figs.1 & 2). According to our protocol we started with an initial scaling and HELBO®-Laser decontamination prior to the surgery to decrease the number of pathologic germs and post op infections. Tooth 18 and 19 in the

left mandible were intended to maintain until the finalization of the prosthetics to give some comfort during temporization with an immediate denture that was placed post op. Preoperative the patient received 1,200 mg of Clindamycin. The patient desired the surgery of tooth removal and ridge augmentation pursued under general sedation.

After nasal intubation and local anesthesia the bridge in the lower was removed and the remaining teeth despite from 18 and 19 as mentioned before (Figs. 3 & 4). After full flap preparation with crestal incision, releasing incisions and exposure of the mental nerve exit, the volume of the severe bone loss was revealed as well as the minor soft



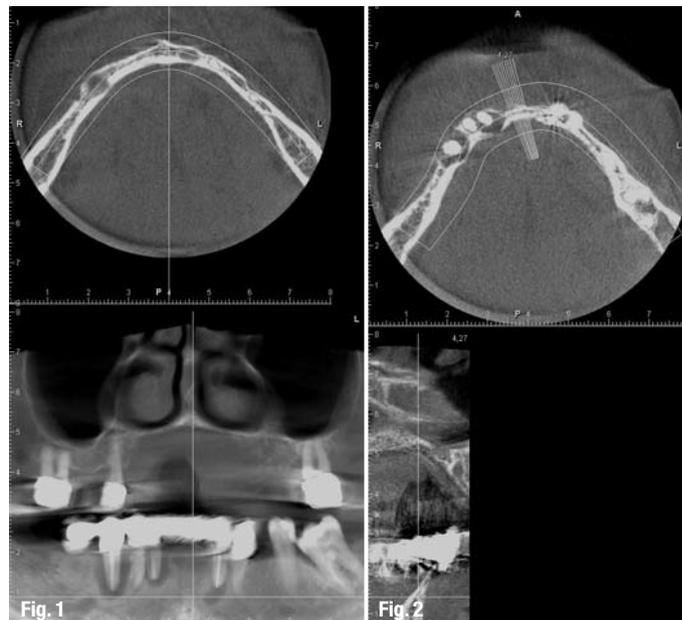

Fig. 1\_Presurgical aspect revealing massive Periodontitis and bone resorption in region 32, 42, 44.

Fig. 2\_The CB-Scan exposing region 32—with partial loss of the buccal and lingual wall region 32–44.



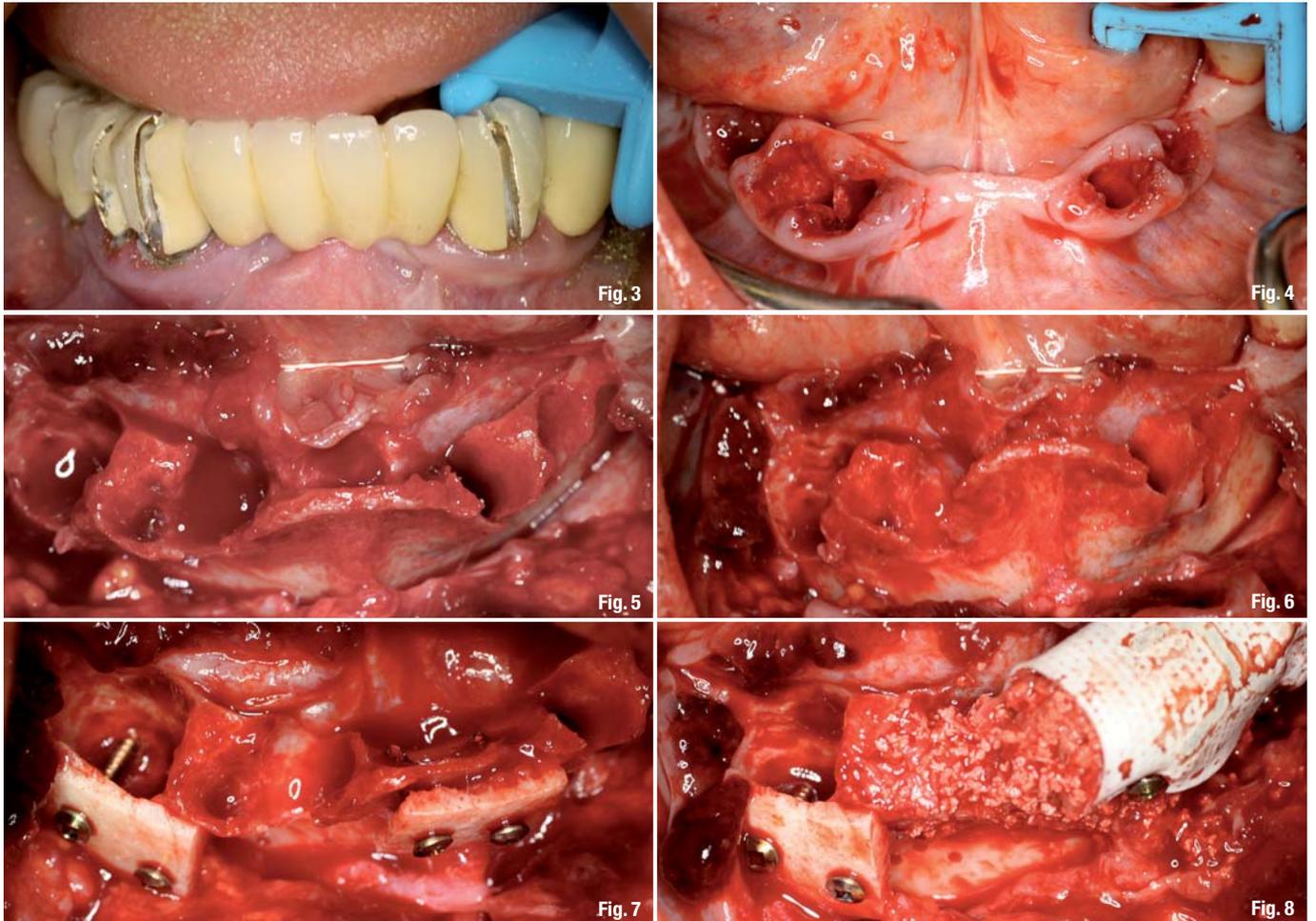

tissue conditions due to inflammatory tissue proliferation (Figs. 5 & 6). The success of 3-D bone augmentation is bonded to primary wound closure and tensionless flap adaptation. Thus, the periosteum is dissected with a scissor from the epiperiosteal connective tissue before augmentation procedures to reduce bleeding and guarantee a flap flexibility without compromising soft tissue and nutritive blood vessels.

For bone augmentation a bone block was harvested via ultrasonic surgery from the retro-molar region distal from 32 of the right mandible (Piezotome II, Acteon France).

This bone block was divided into two halves. One was used for two "bone shields" to create a mold for the grafting material, one was particulated with a bone mill and mixed with defect blood and a  $\beta$ -TCP (Nanobone<sup>®</sup>, Artoss GmbH, Rostock, Germany). The bone blocks were fixed with two osteosynthesis screws (Fig. 7) and the mixture of autogenous bone plus  $\beta$ -TCP in mixing ratio 50:50 was used to fill the gaps and increase the ridge width and height. To increase the bone augmentation material volume an allograft block (Puros<sup>®</sup>, Zimmer Dental) was particulated and added to the mixture. Before placing the material a non resorbable titanium-

reinforced membrane (Cytoplast Ti-250, Sybron Implant Solutions) was adapted lingually and folded to shape the augmentation complex according to the new and desired crest volume (Fig. 8). Upon the non resorbable membranes three xenogenous resorbable membranes (Tutodent<sup>®</sup>, Zimmer Dental) were placed according to the sandwich membrane layer technique to create a better adaptivity to the flaps (Fig. 9) and enhance wound healing. Primary wound closure (Fig. 10) was achieved with a 4-0 metric suture (Gore-Tex<sup>®</sup>, Gore). The patient carried a clamb retained provisional denture that was rebased with a soft material and was instructed to have no solid food for 10 days. Postoperative the patient continued with 1,800 mg Clindamycin, Ibuprofen 600 mg and a decongestant enzyme based medicine (Bromelain-Pos<sup>®</sup>, Ursapharm, Germany). The next day the patient had an expected cheek swelling but was not suffering from pain, after 10 days the sutures were removed. However, 6 weeks later a membrane exposure of the non resorbable membrane was evident, but due to the fact that this is tolerable when the patient is instructed to maintain oral hygiene and re-called once a week, the success of the outcome was not threatened (Fig. 11a). The titanium pins and the titanium reinforced membranes were removed after 4 months.

**Fig. 3** Site before bridge removal and extraction.

**Fig. 4** Surgical Site after bridge removal and extraction of teeth 33, 32, 42, 43, 44.

**Fig. 5** After Cystectomy the dramatic severe horizontal and vertical bone loss is visible.

**Fig. 6** Frontal aspect of the compromised bone situation.

**Fig. 7** Fixation of the autologous bone blocks which have been harvested ultrasonically from the retro-molar region of the right mandible.

**Fig. 8** 3-D crest reconstruction with the "mold-technique" with clearly visible horizontal and vertical augmentation. Fixation of a titanium reinforced ePTFE- membrane with pins.



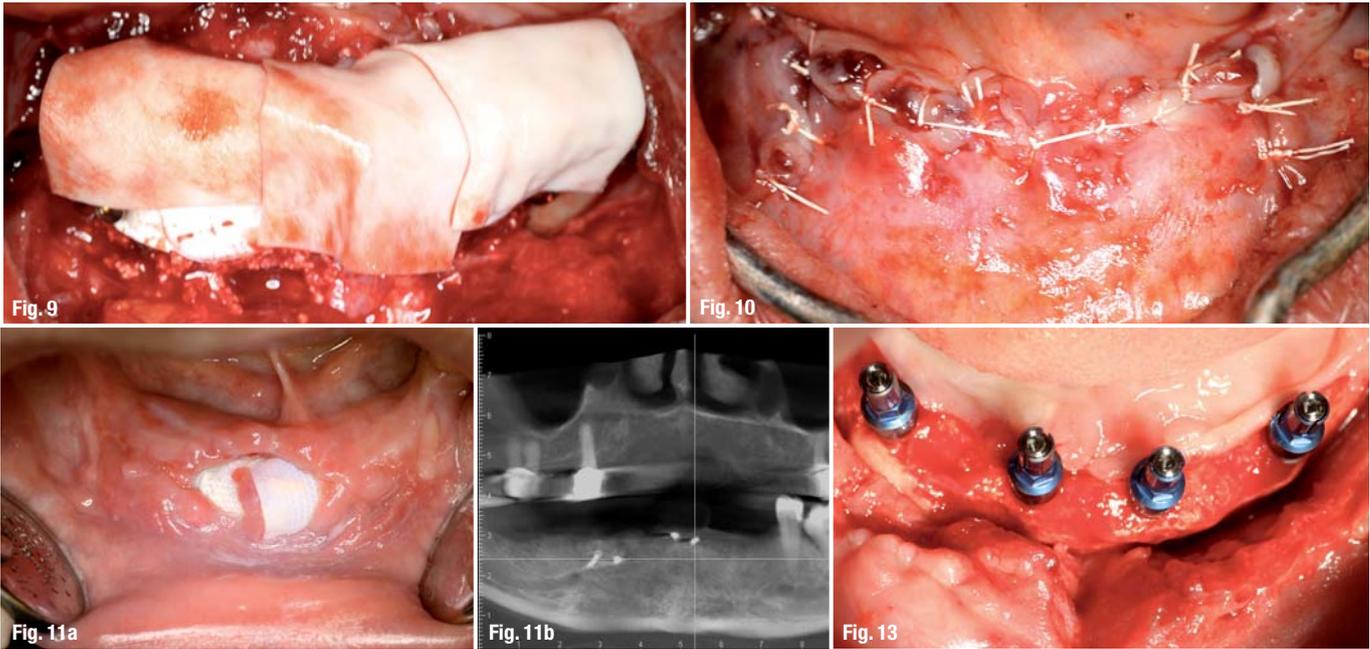

**Fig. 9** Resorbable collagenous membranes are placed upon the non resorbable membranes.

**Fig. 10** Wound closure with 4-0 metric GoreTex sutures after flap mobilisation.

**Fig. 11a** Membrane exposure of the non resorbable ePTFE membrane after 4 weeks. Clearly visible is the enhanced soft tissue situation.

**Fig. 11b** 6 months post surgical the fully reconstructed bone situation is obvious.

**Fig. 12a** CBS of the pre-op region 44 with entire loss of the buccal plate in region tooth 44.

**Fig. 12b** Region tooth 44 after 6 months of healing with fully reconstructed bone prior to implant surgery.

**Fig. 13** Inserted implants in the fully reconstructed bone.

Eight months after augmentation the 2-D aspect of the CBVT showed clear evidence for entire ridge reconstruction of the deficient sites (Fig. 11b) with osteosynthesis screws in position. To emphasize the efficiency and predictability of this technique the pre-op scan of region 28 (Fig. 12a) and the reconstructed bone 8 months later (Fig. 12b) show clear an increase of bone height and width.

The well vascularized bone was used to insert 4 dental implants (4 x 3.75 x 13 BEGO Semados®, BEGO, Germany) for a later bar-retained denture, the healing time is estimated with 8 weeks (Fig. 13) and was not completed before publication, here my apologies to that.



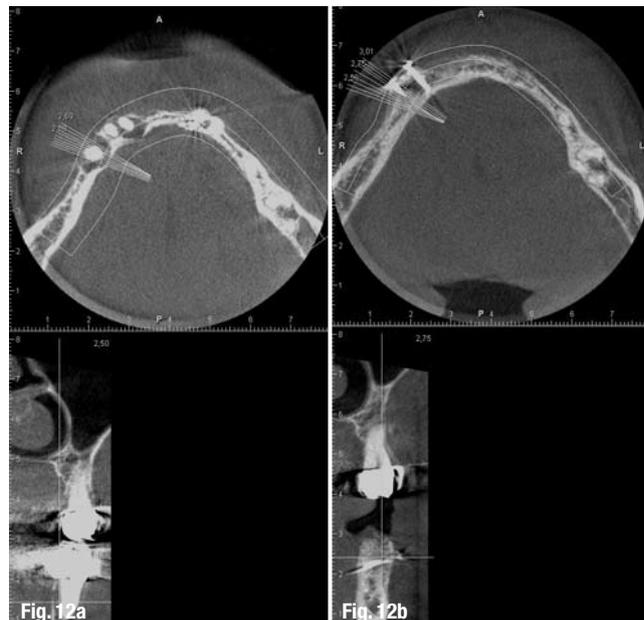

## \_Discussion

3-D bone augmentation in cases with severe bone loss can be accomplished also with a less invasive surgical protocol than the iliac hip graft. The morbidity can be dramatically reduced with the use of ultrasonic devices. Regarding the donor site, which may be favored with the retromolar region patients have close to zero complains if a single incision procedure is performed. Allograft materials may enlarge the volume of the augmentation material and in addition to that the success of  $\beta$ -TCP is not to be questioned. Regarding the long term stability the regenerated bone is superior to pure autologous bone from the iliac crest, which resorption rate is much higher compared to intraoral bone or  $\beta$ -TCP. Reduced pain and postoperative complains should be reduced and enlarges the number of patients willing to undergo oral augmentative procedures.

## \_contact

## implants

### Prof Dr Marcel A. Wainwright

DDS, PhD  
Dentalspecialists  
Kaiserswerther Markt 25–27  
40474 Duesseldorf, Germany  
E-mail: Weinrecht@aol.com  
www.dentalspecialists.de

Universidad de Sevilla  
Facultad de Odontologia  
Calle Avicena s/n  
41009 Sevilla

# It's Time for a ReThink: High Quality at factory-direct Prices



**Spectra-System**  
Six application-specific implants  
All-in-One Package: €115



**Hexagon**



**Tri-Lobe**



**Octagon**



**Zimmer® Dental\***  
Legacy 1 Line  
Legacy 2 Line  
Legacy 3 Line  
Implant: from €100



**Nobel Biocare™\***  
RePlant Line  
RePlus Line  
ReActive Line  
All-in-One Package: from €115



**Straumann™\***  
SX-Plant Line  
All-in-One Package: €145

All-in-One Package: includes implant, abutment, cover screw, healing collar, comfort cap and transfer

**In times of financial constraints –  
look for innovation with the best value!**

Implant Direct sets new standards with high-quality implants with low prices and value added All-in-One™ Packaging for only 115 Euro per implant, including the corresponding prosthetic components. Besides the unique Spectra System, we offer compatible implant systems to Nobel Biocare™, Straumann and Zimmer® Dental. Make a decision today and choose a path of smart solutions and considerably more profit.

\*Registered trademarks of Straumann, Zimmer® Dental and Nobel Biocare™



Tollfree Infoline: 00800 4030 4030  
[www.implantdirect.eu](http://www.implantdirect.eu)  
Europe's No. 1 Online Provider for Dental Implants



**Implant  
Direct™**

simply smarter.