# Rebuilding aesthetics with customised abutments on ceramic implants

## A post-traumatic case

Dr Rouven Wagner, Germany



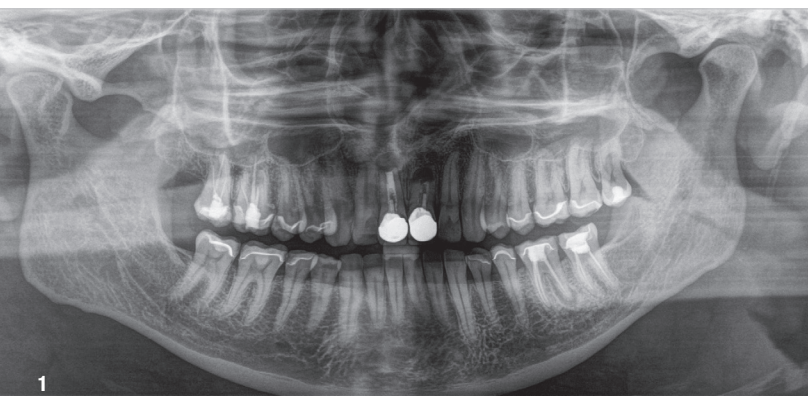

**Fig. 1:** Initial clinical situation in early September 2017.

### Clinical problem

A 35-year-old male patient presented to the clinic of the author in 2017, suffering from constant discomfort in the highly aesthetic zone between teeth #11 and 21. He revealed that he had had an accident at the age of

23 and, as a result, had undergone root canal therapy in 2004. Additionally, he had had two root tip resections in teeth #11 and 21 at another practice, in 2012 and 2014, respectively. He came to the consultation because he was unsatisfied with the prosthetic outcome of wearing fully veneered metal crowns. Unwilling to damage his remaining healthy teeth by having a bridge placed, for instance, he was looking for a metal-free implant solution.

### Clinical evidence

There is a clear trend in implant dentistry today towards a growing demand for and, as a result, clinical use of metal-free implants. These ceramic implants are aimed at achieving high aesthetic outcomes, and the clinical results with regard to osseointegration and biological reaction of the surrounding tissue are increasingly encouraging. Former limitations regarding the selection of prosthetic parts have vanished owing to the increasing indications offered by two-piece ceramic implant



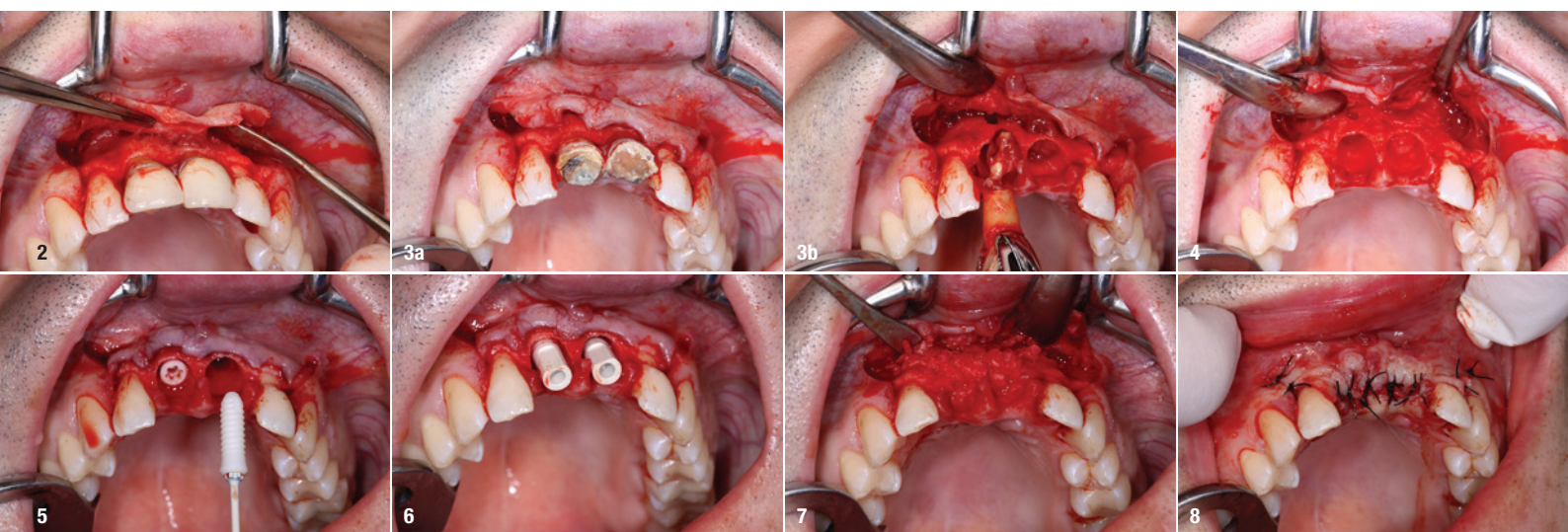

**Fig. 2:** A flap was elevated prior to the extraction. **Figs. 3a & b:** Extraction of teeth #11 and 21. **Fig. 4:** Intra-op situation immediately after extraction. **Fig. 5:** Placement of the two two-piece CERALOG implants. **Fig. 6:** Taking digital impressions for the preparation of the individual abutments. **Fig. 7:** The implants were covered with bony chips. **Fig. 8:** The implants were sutured for covered healing.



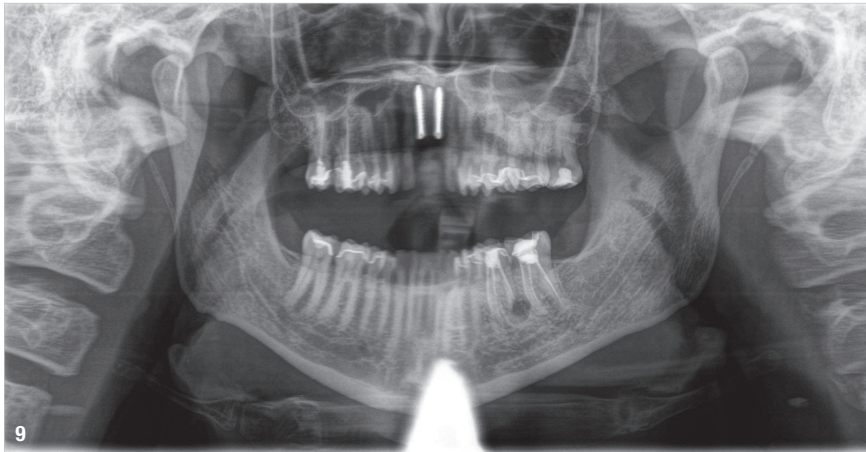

**Fig. 9:** Radiograph immediately after surgery.

systems such as CERALOG Hexalobe (CAMLOG), which was used in the case described in this article.

## Management

Prior to the operation, an immediate implantation treatment plan using the two-piece dental implant system CERALOG was developed on the basis of radiographic imaging (Fig. 1) and 3D planning (Orthophos SL 3D, Dentsply Sirona). In a first surgical step, a flap was elevated, both teeth #11 and 21 were extracted, and extensive periapical cysts were removed (Figs. 2–4). Two implants, 12mm in length and 4mm in diameter, were then immediately inserted (Fig. 5). Afterwards, an

optical impression (CEREC Omnicam, Dentsply Sirona) was taken for the production of CAD/CAM-designed individual abutments (Fig. 6), which were planned to be seated at the implant exposure after six months. The two-piece implants were covered with bony chips gained from the posterior region of the mandible during the surgical procedure by means of a Geistlich SafeScraper TWIST (Geistlich Pharma; Fig. 7). The operation site was then sutured for covered healing of the implants (Fig. 8). In addition, a radiograph was taken immediately after surgery (Fig. 9).

The individual abutments, which had been designed and produced post-

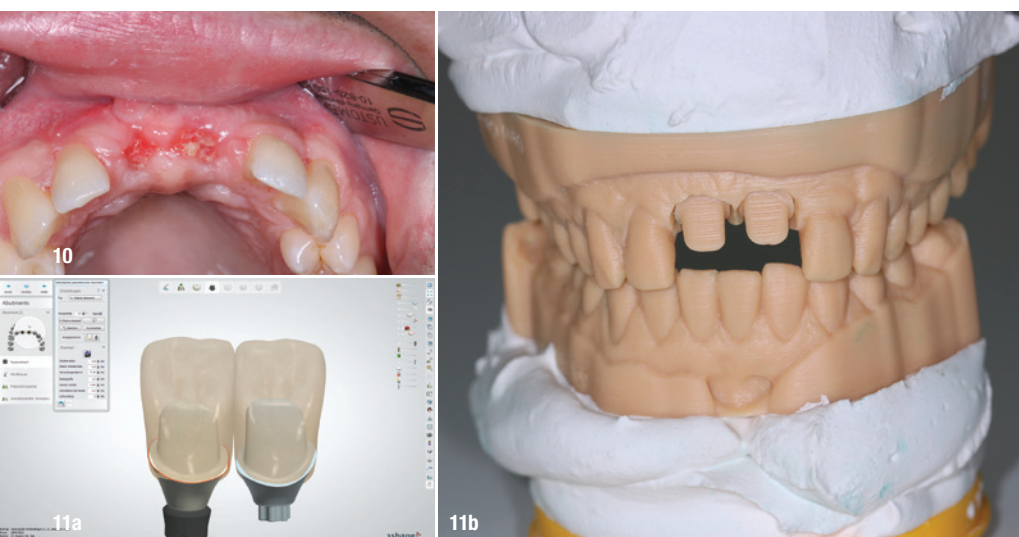

**Fig. 10:** Situation three months after implant insertion. **Figs. 11a & b:** Design and production of the individual abutments and crowns.

# BECOME AN AUTHOR

for **ceramic implants**—  
international magazine of  
ceramic implant technology  
for **implants**—international  
magazine of oral implantology

Interdisciplinary,  
transparent & market orientated



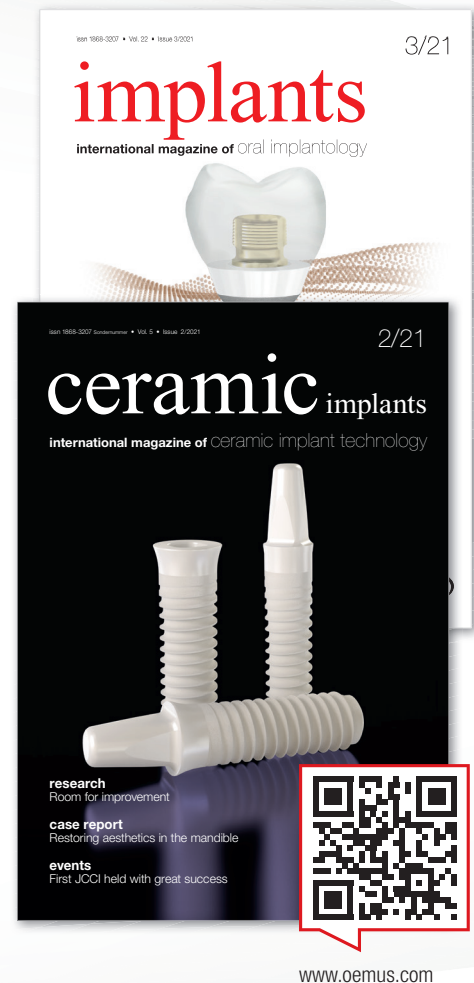

[www.oemus.com](http://www.oemus.com)

**Become part of a successful network  
and benefit from a wide reach and  
high level of awareness**

Your benefits:

- **author's profile at ZWP online**
- **specimen copies**
- **offprints**
- **speaking engagement\***

Please contact Mr **Johannes Liebsch**:  
[j.liebsch@oemus-media.de](mailto:j.liebsch@oemus-media.de)  
Phone: +49 341 48474-140

\*according to the required profile





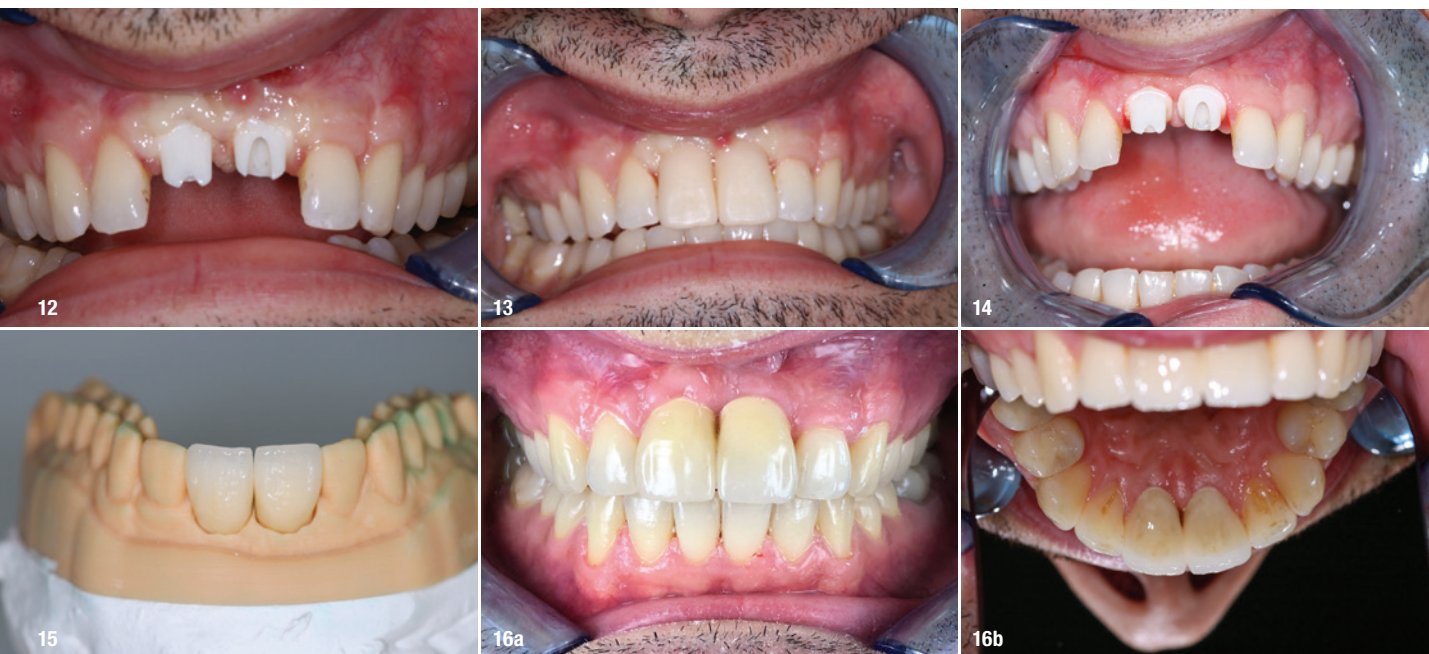

**Fig. 12:** View of the exposed implants with individual abutments in place six months post-op. **Fig. 13:** View of the provisional crowns made of PMMA. **Fig. 14:** Situation at nine months post-op. **Fig. 15:** The definitive crowns made from monolithic lithium disilicate. **Figs. 16a & b:** Situation once the definitive crowns had been inserted, also at nine months.

operatively (DEDICAM Scan & Design Service, CAMLOG), were inserted during the implant exposure and directly covered with prefabricated provisional crowns (Telio CAD, Ivoclar Vivadent). At the follow-up after a healing period of three months, the provisional crowns were removed and replaced with individual IPS e.max single crowns (Ivoclar Vivadent; Figs. 10–11b). Another follow-up followed at six months, at which the individual abutments were seated (Figs. 12 & 13). At nine months postoperatively, the definitive crowns were inserted (Figs. 14–16b).

## Outcome

The two-piece CERALOG Hexalobe implant system is a solid dental implant system which allows the use of highly aesthetic prostheses. Additionally, bone

augmentation procedures can be used effectively in combination with these implants while offering all the flexibility of implants made of titanium. At the follow-up in late 2019, the clinical case had shown stable biological outcomes for more than two years (Figs. 17a & b).

## about the author

**Dr Rouven Wagner** is a Germany-based dentist who specialises in implant dentistry with a particular focus on ceramic implants. He runs a private practice together with Dr Sandra Wagner in the city of Dortmund. The clinical case described in this article was originally part of a presentation given at the 2017 congress of the European Society for Ceramic Implantology in Zurich in Switzerland and was awarded first prize in the digital poster competition.

## contact

**Dr Rouven Wagner**  
+49 231 99770100  
praxisklinik-hohenbuschei.de

Author details



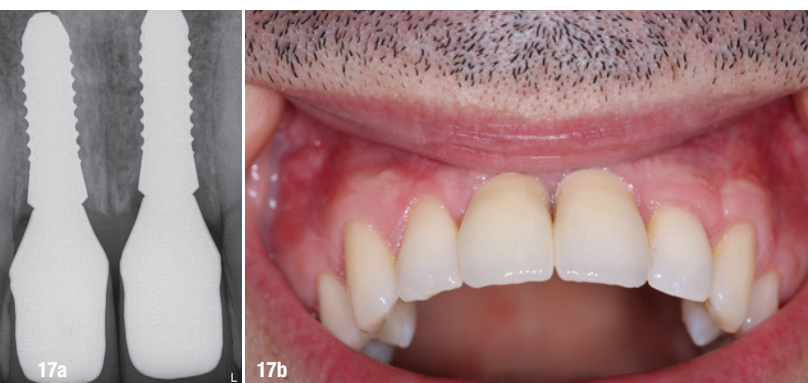

**Figs. 17a & b:** Radiographic and clinical view 18 months post-op.

# ISMI

# INT. SOCIETY OF METAL FREE IMPLANTOLOGY



The innovative specialist society for modern metal-free implantology

## Benefit from the dual membership offer: Join ISMI and IAOCI now

### Benefits

#### Effective public relations

Benefit from a strong community that elevates the marketing of your practice through effective public relations strategies.

#### Personal online member profile

ISMI provides a personal profile of all active members on their website—free of charge. In addition, the ISMI patient platform provides important information for patients and features a search tool with which patients can find their perfect dentist.



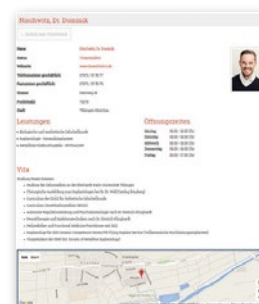

#### Discount on congress fees

Come and join us! Attend the Annual Meeting of ISMI in Berlin on 24 and 25 June 2022 and benefit from first-rate continuing education. ISMI members receive a special discount on the participation fee.

#### Online archive for specialists

Get exclusive access to ISMI's extensive online archive. Discuss all relevant questions regarding metal-free implantology with experts and colleagues from around the world and enjoy free access to the online archive where you will find informative training videos and clinical case reports.

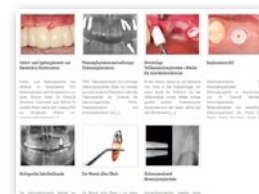

#### Newsletter

The ISMI newsletter keeps you up to date with the latest scientific trends, products, and events on a regular basis. It also features user reports as well as a wide range of information and tips on the subject of metal-free implantology.

#### Specialist magazine

As a member of ISMI, your membership fee includes a subscription of the independently published English language magazine *ceramic implants—international magazine of ceramic implant technology*. Published twice a year, the magazine offers specialist articles and event reports as well as industry- and science-related news from the international world of metal-free implantology. In addition, *ceramic implants* provides information about manufacturers and their latest products.



ISMI e.V. Office Leipzig  
Holbeinstraße 29 | 04229 Leipzig | Germany  
Phone: +49 800 4764-000 | Fax: +49 800 4764-100  
office@ismi.me | www.ismi.me

Become a member of  
ISMI an IAOCI now—  
with our dual membership!





# ceramic is ONLINE!



**Check out the new website!**

[ceramic-implants.info](http://ceramic-implants.info)



**Follow us on LinkedIn!**

[linkedin.com/showcase/ceramic-implants](https://linkedin.com/showcase/ceramic-implants)



**Subscribe to the newsletter!**

[ceramic-implants.info/subscribe](http://ceramic-implants.info/subscribe)



**ePaper!**

[epaper.zwp-online.info/epaper/sim\\_int/cimp/2021/cimp0121?lang=en#1](http://epaper.zwp-online.info/epaper/sim_int/cimp/2021/cimp0121?lang=en#1)





# • implants

The magazine has established itself in the community with great success.  
Now onto the next step: **ceramic-implants.info** is online.  
Check out the website and follow us on   LinkedIn!

