

Immediate implant placement and function in the aesthetic zone

Single-tooth restoration with a narrow-diameter two-piece implant

Dr Roland Glauser, Switzerland



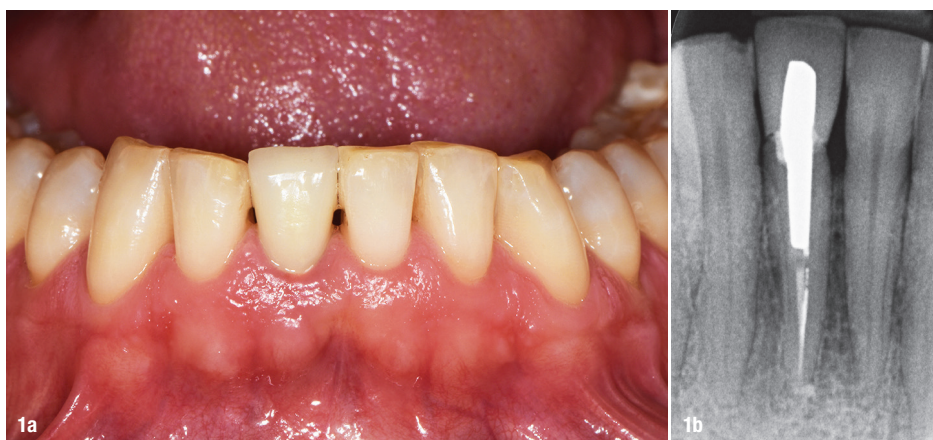

Figs. 1a & b: Frontal clinical view (a) and radiograph of the initial situation (b).

ration in the anterior mandible had to be removed and restored using a narrow-diameter zirconia implant (Patent™ Dental Implant System, Zircon Medical Management) and a crown. The manufacturer of the implant system used offers the possibility of designing dental implants individually using proprietary software, allowing Dr Glauser to tailor the planned implant to the anatomical conditions of the patient.

Recent years have seen a continuous increase in the demand for zirconia dental implants as a result of growing public health awareness and a surge in material sensitivity cases. For one thing, zirconia implants elicit little inflammatory reaction from the peri-implant tissue and provide a particularly high degree of epithelial attachment. In addition, zirconia implants have a rather natural appearance owing to their white, almost tooth-like colour, facilitating highly aesthetic treatment outcomes. For these reasons, among others, zirconia implants pose a viable treatment option for restoration of missing teeth or the replacement of failing restorations in the anterior region. However, implant placement in the aesthetic zone can pose significant clinical challenges. In cases with atrophic changes to the alveolar crest or limited space (especially in the anterior mandible), narrow-diameter implants might be indicated. In the following, Zurich-based dental implant specialist and researcher Dr Roland Glauser presents a clinical case in which a failing post and core resto-

Initial situation

The 45-year-old male patient was referred to my practice. He presented for initial consultation complaining about a crown on his endodontically treated tooth #41 that had become loose. The patient had an accident in his youth which resulted in the traumatic fracture of the mandibular right central incisor. As a result, the tooth had to be endodontically treated and was restored with a gold post and core and a veneered ceramic crown (Fig. 1). The crown had been *in situ* without complications for 22 years. Upon removing the failing crown



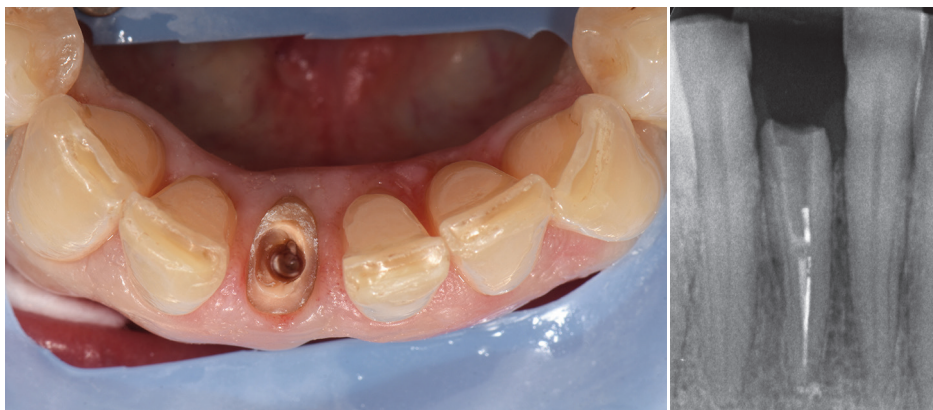

Figs. 2a & b: Occlusal clinical view (a) and radiograph after removal of the insufficient crown and post in region #41 (b).

and the post, a vertical root fracture was discovered (Fig. 2). Therefore, the remaining root was deemed unsalvageable.

Treatment planning

Treatment would involve the extraction of root #41, and the restoration of this area with an immediate implant with immediate function using a provisional crown. Before the surgery, the dental laboratory conducted a spatial analysis on a study model. Additionally, the tooth to be extracted was ground off the stone model, and an implant analogue was placed in the ideal position. Thereafter, the glass fiber post was prepared on the model, and a shell provisional prosthesis was fabricated (Fig. 3). It incorporated wings to be placed on the neighbouring teeth to allow its correct positioning.

Surgical procedure

After local anaesthesia had been administered, a rubber dam was placed for isolation and optimum control of the operative site. Root #41 was then extracted, and the extraction socket was carefully curetted to remove any fibrous tissue and examined (Fig. 4). The osteotomy for the immediate implant was prepared according to the drilling protocol of the implant manufacturer (Fig. 5). An individual two-piece narrow-diameter zirconia implant of 3.5 mm in diameter and 13.0 mm in length (Patent™ Dental Implant System, Zircon Medical Management), which was designed ahead of surgery, was inserted into the prepared osteotomy to a final torque of 28 Ncm, achieving adequate primary stability to proceed with the provisional prosthesis and immediate function (Fig. 6).

Provisional prosthesis and soft-tissue augmentation

Immediately after implant placement, the glass fiber post, which was prepared in advance by the dental laboratory, was inserted into the 3C connection of the implant and cemented in place using RelyX™ Unicem dental cement (3M; Fig. 7). Afterwards, a guided bone regeneration procedure was performed using Bio-Oss Collagen® and a resorbable Bio-Gide® membrane (Geistlich Pharma) to fill the gap between the wall of the extraction socket and the implant (Figs. 8 & 9). A circular hole was punched in the membrane to allow it to be placed over the grafted site with the implant penetrating through, enabling provisionalisation. The post was then isolated to avoid any chemical reaction between the glass fiber post and the composite. The provisional prosthesis was relined on the post with flowable composite (Fig. 10). The wings were subsequently cut off, and the crown was polished. The crown was cemented using a temporary cement (Temp-Bond™, Kerr Dental), and a lingual vent hole allowed for excess cement to be evacuated. A connective tissue graft was placed labially to bulk up the soft tissue and increase volume (Fig. 11). The grafted site was finally sutured closed (Fig. 12).

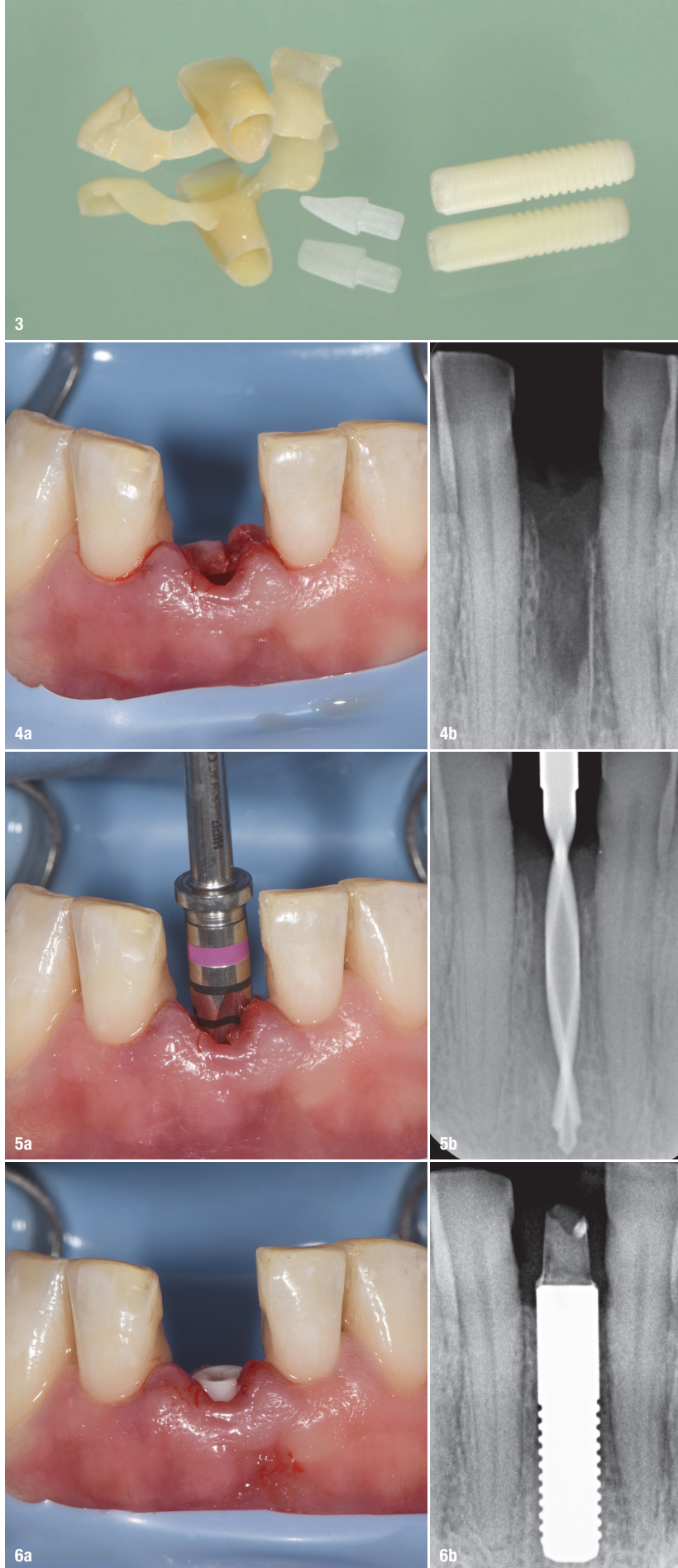

Fig. 3: From left: The shell provisional prosthesis with wings to be supported on the neighbouring teeth, the glass fiber post prepared in advance, and the individual narrow-diameter implant. **Figs. 4a & b:** Frontal clinical view (a) and radiograph after root extraction (b). **Figs. 5a & b:** Frontal clinical view (a) and radiograph of the osteotomy preparation (b). **Figs. 6a & b:** Frontal clinical view (a) and radiograph after immediate implant placement (b).



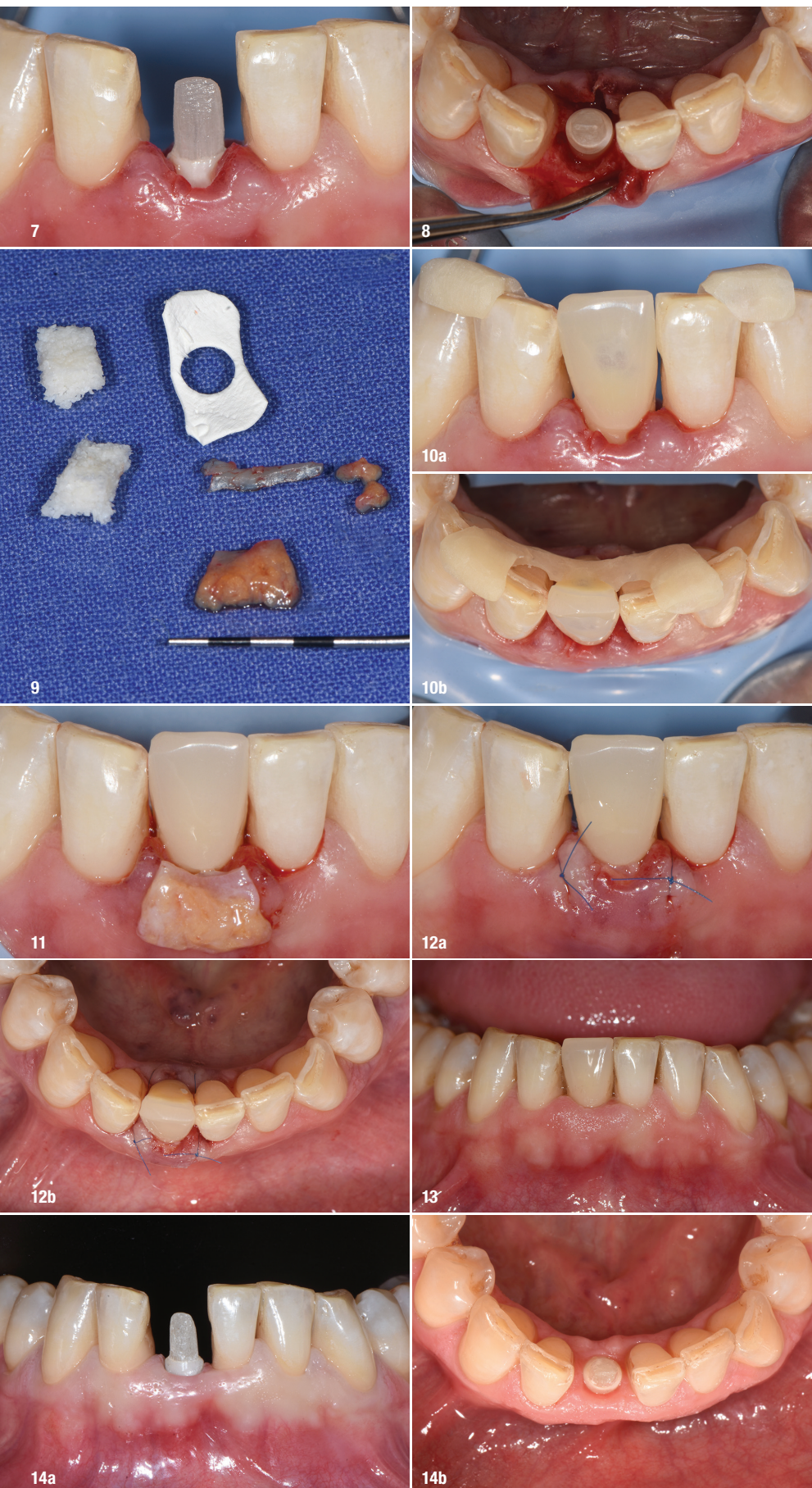

Healing and definitive restoration

At the three-week follow-up, healing was considered uneventful (Fig. 13). At the nine-month follow-up (Fig. 14), a conventional full-arch impression was taken, which served as the basis for the fabrication of the master model and the definitive crown by the dental laboratory (Figs. 15 & 16). At the ten-month follow-up, the definitive prosthesis was delivered (Fig. 17). At the 12-month follow-up, the definitive prosthesis was considered highly aesthetic, and the peri-implant soft-tissue conditions were stable and healthy (Fig. 18).

Discussion

Restoring mandibular incisors with dental implants is a surgical and prosthetic challenge owing to the lack of space. Treatment planning with the final prosthetic outcome in mind is critical. The procedure described here employs a guided approach based on the crown position. Surgically, immediate placement requires a more lingual position of the implant, leaving some space between the implant and buccal plate, hence the guided bone regeneration procedure, in which some bone substitute was placed in the gap to support the buccal plate and maintain bone volume. To further enhance aesthetics and volume, a fibrous tissue graft was placed just under the cervical part of the crown. Moreover, the implant used incorporates a true soft-tissue-level design and is placed at the equigingival level. This means that its crown margin is clearly visible and accessible during the entirety of the prosthetic proce-

Fig. 7: Frontal clinical view of the glass fiber post cemented in place. **Fig. 8:** Occlusal clinical view prior to guided bone regeneration. **Fig. 9:** Bio-Oss Collagen®, resorbable Bio-Gide® membrane, and connective tissue graft. **Figs. 10a & b:** Frontal (a) and occlusal clinical views of the cemented provisional crown (b). **Fig. 11:** Frontal clinical view of the connective tissue graft *in situ*. **Figs. 12a & b:** Frontal (a) and occlusal clinical views of the sutured grafted site (b). **Fig. 13:** Frontal clinical view three weeks post-op. **Figs. 14a & b:** Frontal (a) and occlusal clinical views at the nine-month follow-up, before final impression taking (b).



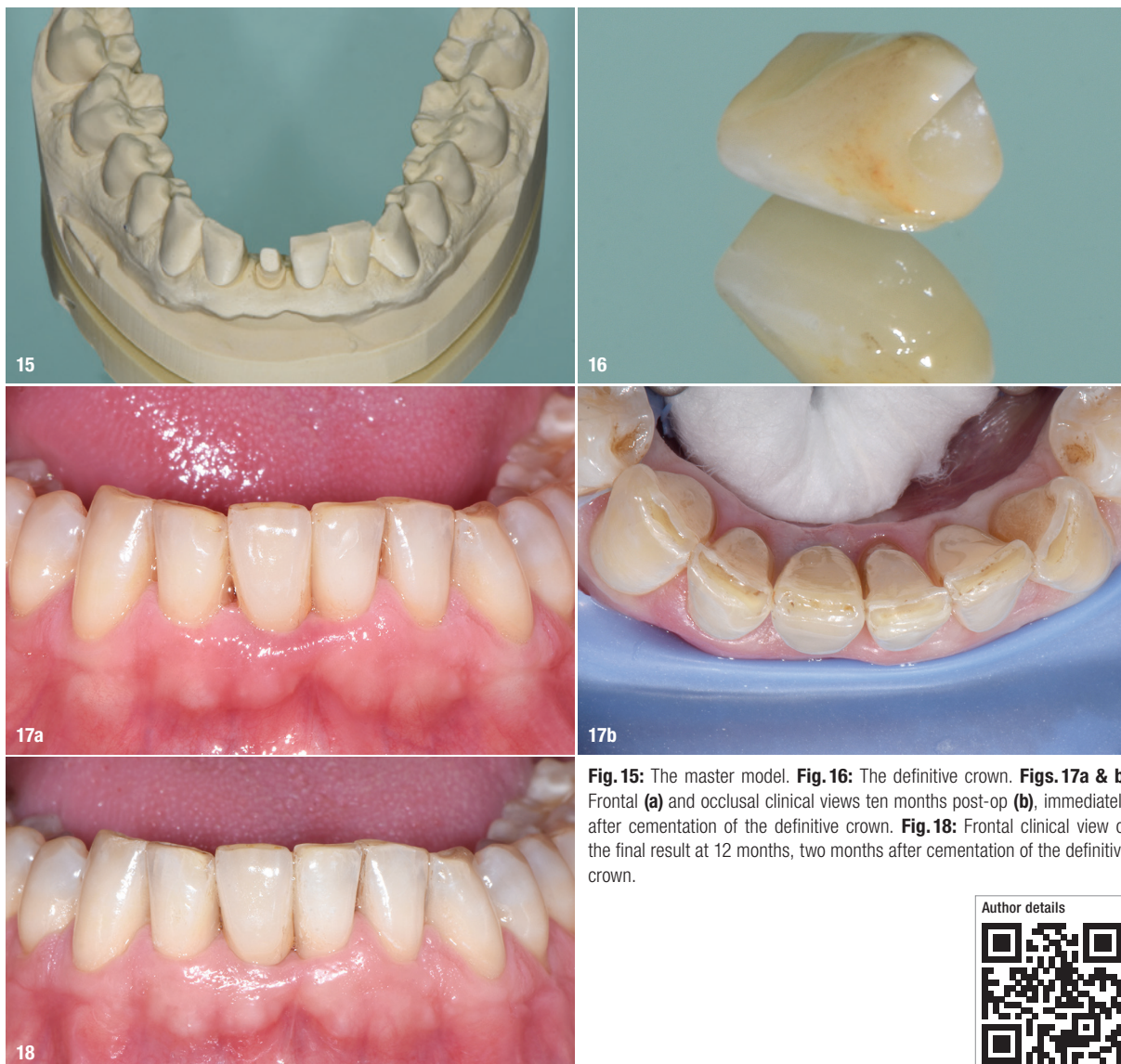

Fig. 15: The master model. **Fig. 16:** The definitive crown. **Figs. 17a & b:** Frontal (a) and occlusal clinical views ten months post-op (b), immediately after cementation of the definitive crown. **Fig. 18:** Frontal clinical view of the final result at 12 months, two months after cementation of the definitive crown.

Author details



ture. For the same reason, excess cement can be easily and completely removed after cementation of the glass fiber post. Designing the provisional prosthesis with a vent hole allows any excess cement to be evacuated lingually instead of being pushed down into the sulcus. As a result, the risk of cementitis due to subgingival cement remnants is virtually non-existent.

Conclusion

For implant-supported restorations in the aesthetic zone, especially in the anterior mandible, where there might be limited space, the narrow-diameter zirconia implant used in the case described presents a viable treatment option. One year after surgery, the treatment outcome was considered functional and highly aesthetic thanks to the beneficial soft-tissue integration of the implant, and an increase of keratinised gingiva could even be observed.

Another factor decisive for the excellent treatment outcome was that I was able to design the implant individually in advance using the proprietary design software of the implant manufacturer and, by doing so, tailor it to the unique anatomical conditions of the patient.

contact



Dr Roland Glauser

Cosmodent AG
am Bahnhofplatz
Bahnhofplatz 9
8001 Zurich
Switzerland
+41 44 266 1111
www.cosmodent.ch