

Delayed **immediate** implant placement and direct **soft-tissue** management

A 12-month follow-up

Dr Haki Tekyatan, Germany



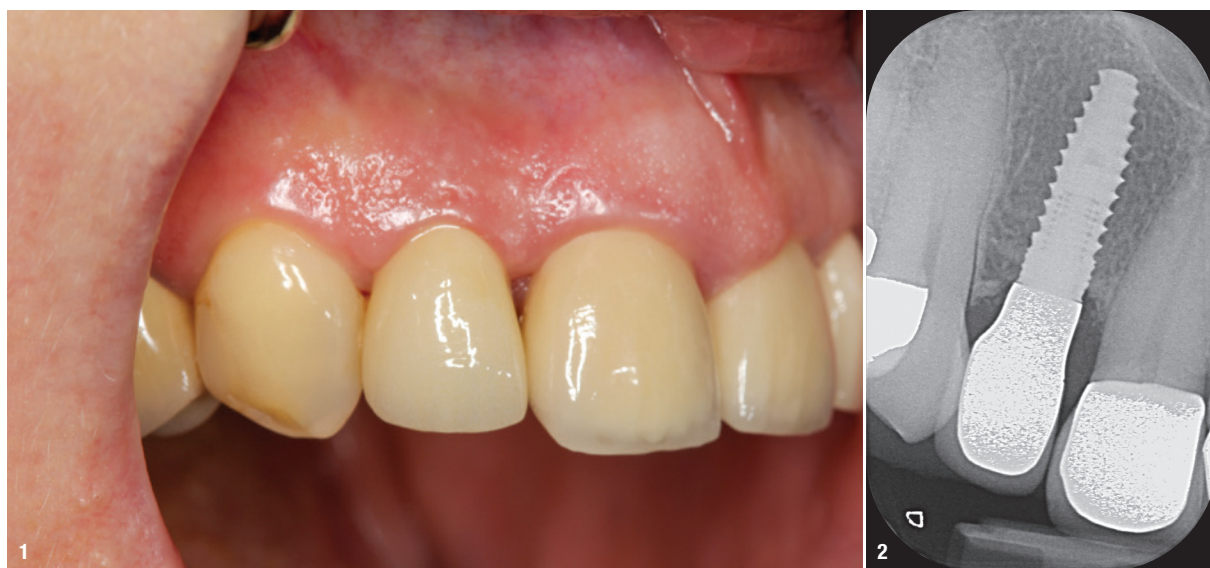

Fig. 1: Clinical situation 12 months after restoration. Stable, non-inflamed soft-tissue conditions. Distally almost complete and mesially partial formation of papillary structures. **Fig. 2:** Radiograph 12 months after restoration. Stable, well-developed osseous structures could be seen around the implant, along with complete integration of the implant. CERASORB Foam had been completely resorbed and replaced by endogenous bone.

This follow-up after 12 months concerns the current clinical and radiological condition of a case previously documented in a published report,¹ more specifically an implantological treatment in region #12. In summary, endodontic treatment of tooth #12 had failed, the tooth was not worth preserving and it was thus extracted in a minimally invasive manner. Local bone and alveolar management were carried out using bio-functionalised (injectable platelet-rich fibrin or A-PRF) CERASORB Foam (curasan), a biomimetic, regenerative β -tricalcium phosphate collagen matrix. Six weeks after the alveolar management, delayed immediate implantation was carried out using a surgical guide and implant position was confirmed via an intraoperative scan. The scan was used to produce a new, special individualised PEEK healing abutment. Another six weeks later, implant exposure and direct soft-tissue management took place in the healing phase with the special PEEK healing abutment. Finally, the fitting of a ceramic crown was carried out. This allowed the creation of favourable conditions under appropriate circumstances and with targeted procedures in order to achieve an aesthetic, prognostically reliable

and predictable result. A clinical examination and a radiographic follow-up were carried out after 12 months (Figs. 1 & 2).

Conclusion

The expectations of our implantology patients are very high, particularly in the aesthetically relevant area. It is of particular importance to use targeted procedures and methods to preserve soft tissue and bone for long-term functional and aesthetic success and to ensure the prerequisites for this. In our case, the 12-month follow-up showed stable clinical and radiological conditions to continue ensuring an aesthetic, safe and predictable result.

About CERASORB Foam

The precise filling of bone defects has an important influence on bone regeneration. In this context, the biomimetic, fully resorbable, hydrophilic and malleable β -tricalcium phosphate collagen matrix CERASORB Foam scores highly in every respect.

CERASORB Foam is a matrix of porcine collagen (Type I) and highly porous pure-phase β -tricalcium phosphate granules (CERASORB M, CERASORB Classic) of different sizes and densities. The granules are embedded in the collagen and are fixed by its fibres.

Convenient to use

The collagen gives CERASORB Foam its particularly user-friendly properties. Moistened with blood from the defect or mixed with platelet rich fibrin (PRF), the initially dry material can be modelled and then positioned precisely and comfortably in the defect.

Synergy effects through the CERASORB collagen matrix

Collagen has a high binding capacity for physiological fluids. The resulting large area of contact with the surrounding vital bone allows bone-forming cells to integrate the material and facilitates the absorption of nutrients and proteins. This allows collagen to support bone regeneration early on.

The special CERASORB collagen matrix can hold a granulate content of 85% by weight and thus ensures high volume stability after degradation of the more quickly

resorbable collagen. The high porosity of the granules in turn offers a stable scaffold for the newly forming bone.

Complete bone regeneration

CERASORB Foam is completely degraded and replaced by autologous bone. Degradation of the biomaterial with the simultaneous formation of new bone leads to the restoration of healthy bone. Resorption occurs in several phases and can easily be followed using radiography.

Literature

1. Tekyatan H. Delayed immediate implant placement and direct soft-tissue management. implants. 2021;3:6–12.



contact

curasan AG

+49 6027 409000, www.curasan.de

AD

SUBSCRIBE NOW!

implants—international magazine of oral implantology

Interdisciplinary, transparent & market orientated



ONLINE
SUBSCRIPTION HERE



www.oemus-shop.de

Fax: **+49 341 48474-290**

I would like to subscribe for the following journals:

- ☐ implants—international magazine of oral implantology 4 issues p.a. € 44*
- ☐ ceramic implants—international magazine of ceramic implant technology 3 issues p.a. € 40*

Terms & Conditions: The subscription may be cancelled in written form without due justification within 14 days of order by contacting OEMUS MEDIA AG, Holbeinstraße 29, 04229 Leipzig, Germany. Dispatching notification in good time will suffice. The subscription is automatically extended by another twelve months if it is not cancelled in written form 6 weeks prior to the end of the reference period.

* All prices include VAT, shipping and handling.

Last Name, First Name

Company

Street, ZIP, City, Country

E-mail

Credit Card Number

Expiration Date

Security Code

Stamp

Signature